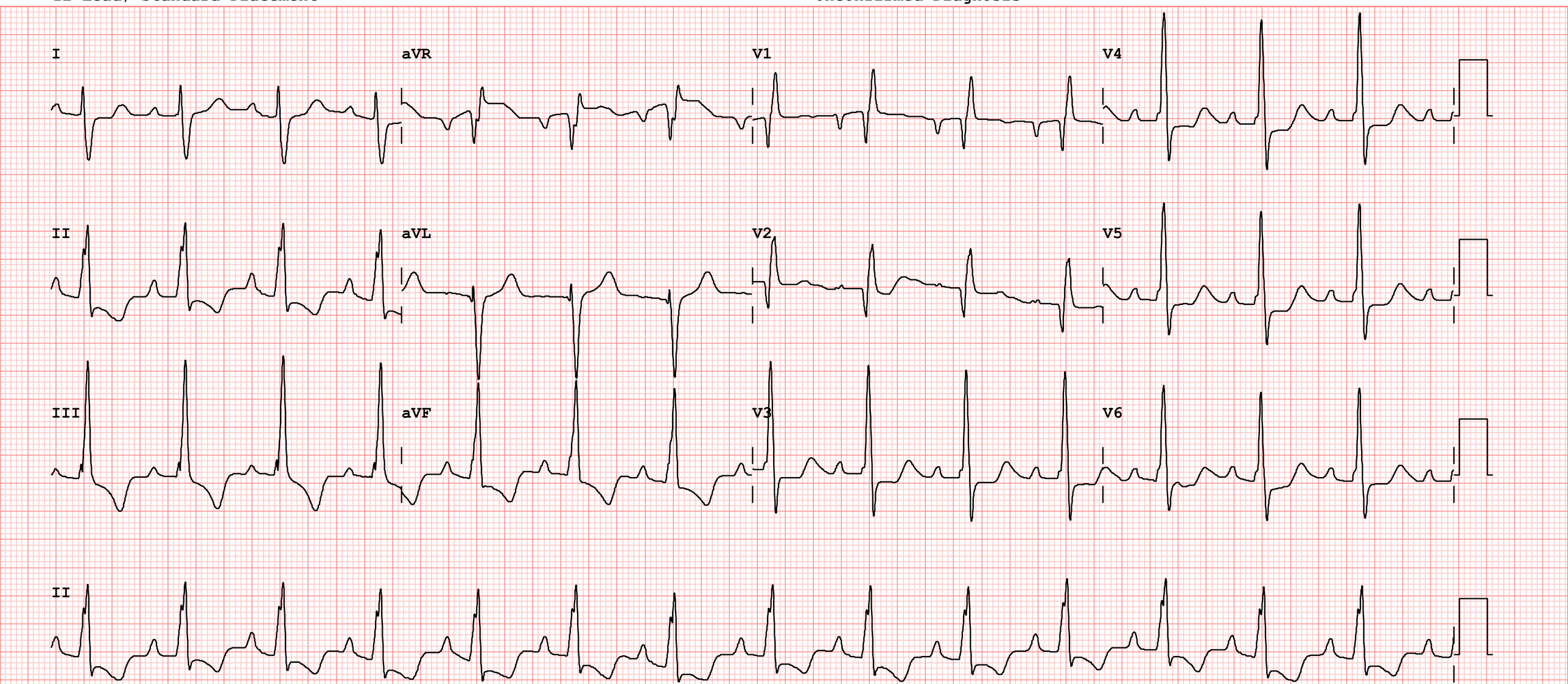
SHAHEEN 08/07/2024 10:40:09

40 Years Female SRINIVASA HEART CENTRE,HNK,WGL.

Rate	86	. SECOND DEGREE AV BLOCK, MOBITZ II	multiple P waves
RR	698	. BIATRIAL ENLARGEMENT	P>80mS,<-0.15mV V1 &>0.30mV 2 lds
PR	213	. RIGHT BUNDLE BRANCH BLOCK	QRSd>120, terminal axis(90,270)
QRSD	130	. PROBABLE ANTEROSEPTAL INFARCT, OLD	Q >30mS & abn ST-T, V1-V2
QT	401	. REPOL ABNRM SUGGESTS ISCHEMIA, DIFFUSE LEADS	ST-T neg, ant/lat/inf
QTcB	480		
QTcF	452		
--AXIS--			
P	60		
QRS	98		
T	-73		

- ABNORMAL ECG -

12 Lead; Standard Placement Unconfirmed Diagnosis



Device: Speed: 25 mm/sec Limb: 10 mm/mV Chest: 10.0 mm/mV F 60~ 0.15-150 Hz 100B CL P?